Peripheral primitive neuroectodermal tumor of seminal vesicles: Is there a role for relatively aggressive treatment modalities?

Alessandro Crestani 1 , Andrea Guttilla 1 , Mario Gardi 2 , Marina Gardiman 3 , Fabrizio Dal Moro 1 , Claudio Valotto 1 , Filiberto Zattoni 1

Figure 1.
Transabdominal ultrasound of the pelvis showing a lesion arising from the right seminal vesicle.

Figure 2.
CT scan of the pelvis showing two rounded cysts.

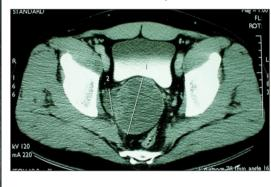

Figure 3.

IVP showed that the right superoexternal margin of the bladder
wall was impressed.

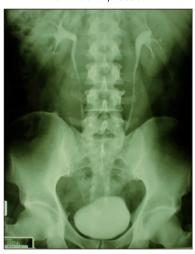

Figure 4.Pathological result showed a monotonous pattern of small round cells.

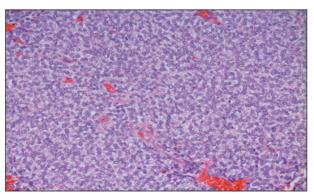

Figure 5.

Histoimmuno-chemistry showed CD 99 positivity, a typical small round cells marker of Ewing's sarcoma/PPNET.

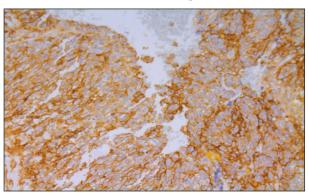

¹ Department of Gastroenterological, Oncological and Surgical Sciences, Urology Clinic, University of Padua, Italy;

² Department of Urology, S. Antonio Hospital, Padua, Italy;

³ Department of Oncological and Surgical Sciences, Division of Pathology, University Hospital of Padua, Italy,